1:41 🕫			.ıI ≎ ■						
	Patient Search								
Patient Sea	ırch								
Patient Info	ormation E	ncounter Inforr	nation						
Name									
Name must co	ntain at least tw	o characters							
DOB									
MM/DD/Y	YYY 🗎								
MRN									
Phone Num	ber								
Phone number	must contain a	t least seven cha	racters						
Search									
	<u>A</u>	Q	£0}						
Schedule	Patient List	Search	Settings						

Once in the Capture app, enter the MR# to search for a patient. You may also select the patient from your patient list.

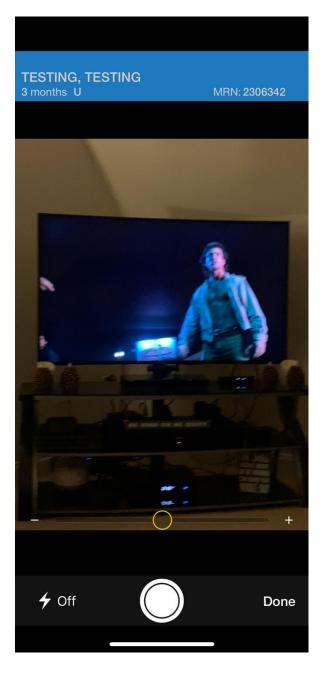

Take the picture of the finding, which in this case, on this 3 month old with the unusual last name of 'Testing', is a skin lesion that looks suspiciously like Mel Gibson from the 1987 classic film 'Lethal Weapon'.

2:31 🗸		al 🗟 🕞
TESTING, TEST 3 months U	ΓING	MRN: 2306342
Cancel	Details	Save
NAME		
2020-01-10 02.31	.30	۲
CONTENT TYPE		
📋 Burn		
Clinical Ph	notos	\checkmark
Continuity	of Care	
Dermatolo	рду	
Diagram		
Endoscop	у	
Image Co	mment	
Person Ph	noto	
Sensitive		
Surgery		
Transition	of care/Referra	al summary
-		_

Select 'Clinical Photos' and hit 'Save'. If a sensitive photo, select 'Sensitive' and then hit 'Save'.

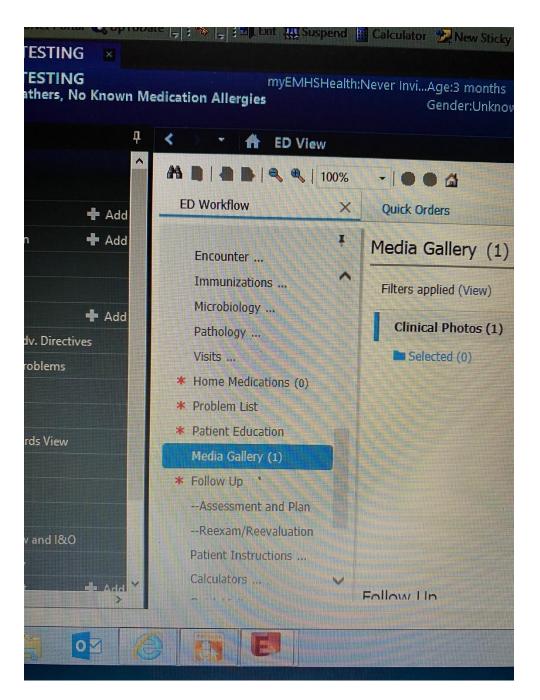

Go to the 'ED Workflow' where you typically start your ED note and DC instructions, and then select 'Media Gallery'.

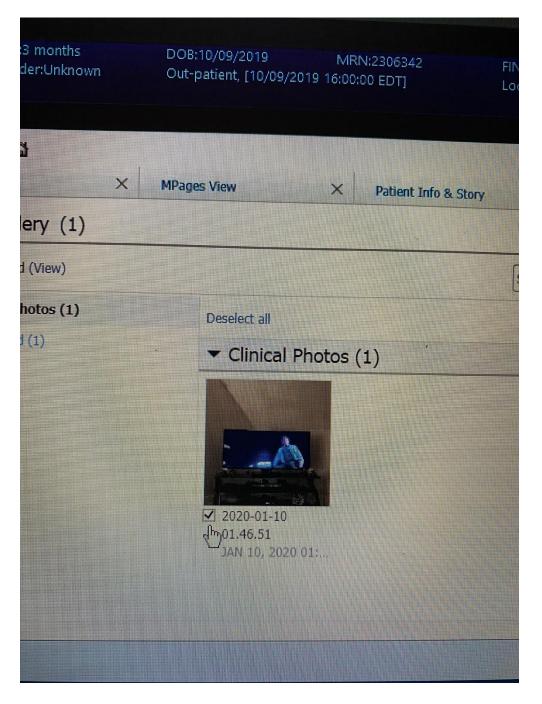

Once in the patient's Media Gallery, go into clinical photos if not already the default view, and click on the box in the lower left corner.

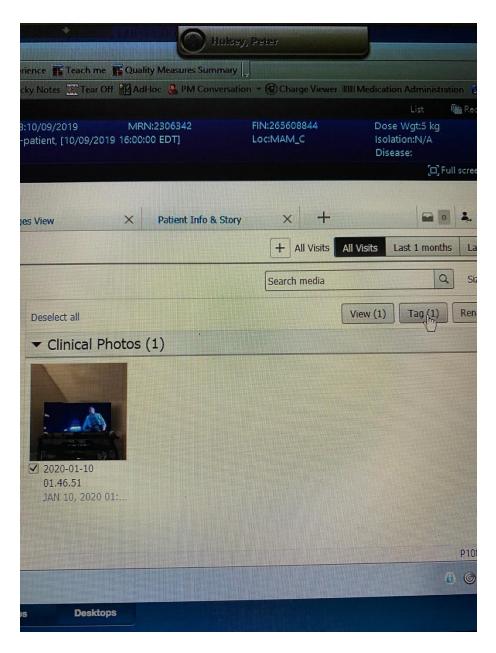

Once the box is checked, hit the 'Tag' button to tag the photo. Not pictured on this screen, just to the right of the 'Tag' button, is 'Inactivate'. Use this button if you send the photo to the wrong chart or folder, and the photo will be removed from the Media Gallery.

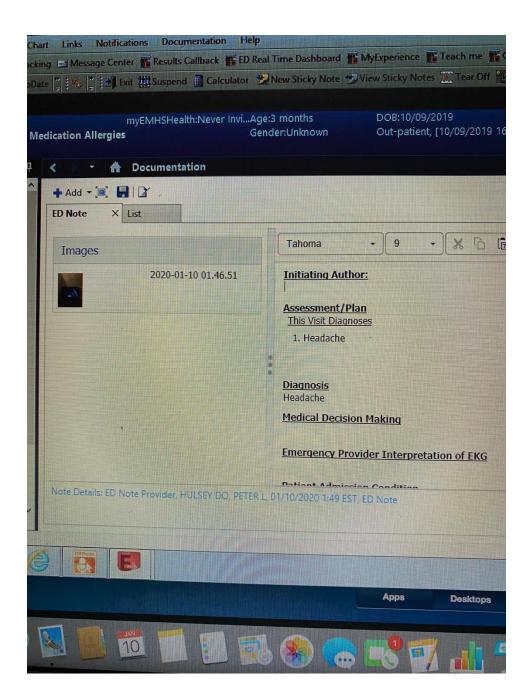

It will show up in the note where the tagged radiology findings appear. If the note was already opened before you tagged the photo, you may need to either wait, or close the note and then re-open it. The tagged photo will then appear in the left hand column.

ionths	DOB:10/09/2019 MRN	:2306342	
Unknown	Out-patient, [10/09/2019 16:00:0	2300342 0 EDT	FIN:265608844
	- as patient, [10/03/2013 10:00:0	DEDIJ	Loc:MAM_C
Tahoma	- 9 - 🗶 🕞 🗊	I d b l D	· · · · ·
Lanonia		► → B	<u>I U</u> S <u>A</u> - ≡
Physical Exam		***************************************	
Vitals & Meas	remente		
	/T: 5 kg BMI: 31.25		
A THE PROPERTY OF A DESCRIPTION OF A DES			
appears norma	c membranes normal bilaterally. Moist oral , without evidence of swelling, erythema,	mucous membranes	. Posterior oropharynx
sweinny.			
Cardiovascula	ar: Normal peripheral perfusion. No edema	. Heart is regular rate	e and rhythm with no
murmurs, gallo	ps, or rubs.		
retractions.	Respirations are non-labored. Lungs are ev	en and clear to ausc	ultation bilaterally. No
	lert and interactive. Level of consciousness	is appropriate for an	
Skin: Warm o	ry. Skin lesion looks oddly like Mel Gibson f	rom the 1987 classic	e. film 'Lethal Weapon'
Procedi			
Procedi			
01/10/2020 1:49 1	ST ED Note		
01710/2020 1.431			Si
	Apps Desktops		
		•	

Create some space at the end of your physical exam, or whichever field for which the photo is appropriate. Then, just like with the tagged radiology findings, tag it and drag it.

VCW_PD_PROD ITSTIFIC. ITSTIFIC. ITSTFFER. ISSTFFER. ISS	Deversion:							INCHES PROVIDENCE				
g Message Center Results Callback ED Real Time Dashboard MyExperience Teach me g and the state of the state									V	CWLPD	PRO	D
g Message Center Results Callback ED Real Time Dashboard MyExperience Teach me g and the state of the state			P		111-1	TESTIN Internet	KG, TES	s I IPSKa				enery I
Images Images						ima Dar	hhand	THE NA	Evenetion		Torch	
myEMHSHealth:Never InviAge:3 months DOB:10/09/2019 Out-patient, [10/09/2019 Out-patient, [10/09/2019 Out-patient, [10/09/2019 Add - (a) Add - (a) Add - (a) B I U S A- Respiratory: Respirations are non-tapored. Lungs are even and clear to auscultation bilaterally. Not Neurologic: Alert and interactive. Level of consciousness is appropriate for age. Skin: Warm, dry. Skin lesion looks oddly like Mel Gibson from the 1987 classic film 'Lethal Weapon'												
Itication Allergies Gender:Unknown Out-patient, [10/09/2019 Add - Documentation Add - Documentation Add - Documentation Add - Documentation ED Note List Tahoma 9 X D P P P P P P P P P P P P P P P P P P	: _ 3 🍑 _ 3	Shrow W	ndspenio	En carcon			ST LEGICE	910	w slicky	HUICE	alle .	
Allergies Gender:Unknown Out-patient, [10/09/2019 Add - Documentation Add -		myEM	HSHealt	h:Never Ir	wiAge:3	month	s		DOB:1	0/09/2	019	
Add -	lication Aller								Out-pa	atient,	[10/09	9/2019
Add -		A Docu	montat	ion								
ED Note × List Tahoma 9 • • • • • • • • • • • • • • • • • •			ITTENTER E									
Tahoma 9 9 8 9 9 9 9 9 9 9 9 9 9 9 9 9 9 9 9												
Respiratory: Kespirations are non-labored. Lungs are even and clear to auscultation bilaterally. We Neurologic: Alert and interactive. Level of consciousness is appropriate for age. Skin: Warm, dry. Skin lesion looks oddly like Mel Gibson from the 1987 classic film 'Lethal Weapon' Images	ED Note	× List										
Neurologic: Alert and interactive. Level of consciousness is appropriate for age. Skin: Warm, dry. Skin lesion looks oddly like Mel Gibson from the 1987 classic film 'Lethal Weapon' Images	Tahoma		9	- 3	6) (È	+ -	*	в <i>I</i>	U	S	<u>A</u> - [
		D Note Prov	ider, HU	LSEY DO,	PETER L, 1	01/10/2	I 2020 1:4	19 EST,	ED Not	•		

An 'Images' section will be created. If you took multiple photos, just tag them all at once, and drag the remaining photos into the 'Images' section. Insert the required phrase (noted in the email) below the photos.

Optionally, you may use Auto text: **/Camera_Capture_Verbal_Consent** which will insert a statement: "I obtained verbal consent from the patient to obtain a picture of the area of clinical concern for documentation purposes."

From the start to finish, this process can take as little as 2 minutes.